COLORECTAL CANCERS DIFFER IN RESPECT OF PARP-1 PROTEIN EXPRESSION

Violetta Sulzyc-Bielicka¹, Pawel Domagala², Jolanta Hybiak², Anna Majewicz-Broda², Krzysztof Safranow³, Wenancjusz Domagala²

¹Department of Clinical Oncology, Pomeranian Medical University, Szczecin, Poland ²Department of Pathology, Pomeranian Medical University, Szczecin, Poland ³Department of Biochemistry and Medical Chemistry, Pomeranian Medical University, Szczecin, Poland

> Recent findings raise the possibility of PARP inhibitor therapy in colorectal cancers (CRCs). However, the extent of PARP-1 protein expression in clinical specimens of CRC is not known. Using immunohistochemistry we assessed PARP-1 protein expression in tissue microarrays of 151 CRCs and its association with the patient's age, sex, Astler-Coller stage, grade and site of the tumor. High PARP nuclear immunoreactivity was found in 68.2% (103/151) of all cases. In turn, 31.8% (48/151) of tumors showed low PARP expression, including 9 (6%) PARP-1 negative CRCs. There was a significant association of PARP-1 expression with the site of CRC and Astler-Coller stage. A high PARP expression was noted in 79.1% of colon vs. 53.9% of rectal tumors (p = 0.001). The mean PARP-1 score was 1.27 times higher in colon vs. rectal cancers (p = 0.009) and it was higher in stage B2 vs. stage C of CRCs (p = 0.018). In conclusion, the level of PARP-1 protein nuclear expression is associated with the tumor site and heterogeneous across clinical specimens of CRC, with the majority of CRCs expressing a high level but minority - low or no PARP-1 expression. These findings may have a clinical significance because the assessment of PARP-1 expression in tumor samples may improve selection of patients with CRC for PARP inhibitor therapy.

Key words: PARP-1, colorectal cancer, PARP inhibitor, colorectal cancer therapy.

Introduction

Poly(ADP-ribose)polymerase-1 (PARP-1) is a nuclear enzyme activated by DNA breaks and engaged in the repair of DNA single-strand breaks *via* base excision repair pathway (BER) as well as in regulation of transcription and cell cycle [1]. PARP inhibitors disrupt BER rendering this repair pathway inactive what leads to increased levels of persisting single-strand breaks, with DNA double strand breaks (DSB) upon replication as the end result. Tumor cells with defects in homologous recombination, such as *BRCA1*-associated breast cancers, cannot repair DSBs, hence PARP-1 inhibition results in synthetic lethality in *BRCA1* and *BRCA2*-deficient cell lines [2, 3]. Based on these results and preclinical studies that followed, clinical trials of PARP inhibitors in treatment of *BRCA1*-associated and triple negative breast cancers have been initiated [4, 5] although results have not always fulfilled the expectations [5]. One reason may be that a certain percentage of *BRCA1*-associated cancers and triple-negative breast cancers had a low expression of or did not express nuclear PARP-1 protein [6, 7] so lack of the target protein could influence the results.

PARP-1 may play an important role in carcinogenesis of CRC [8, 9]. Based on preclinical studies which showed that PARP inhibitors can enhance the radiosensitivity and synergize with chemotherapy in experimental models of CRCs, several clinical trials have recently been initiated with the use of four PARP inhibitors in patients with CRC (reviewed in [10]). The goal is to elu-

cidate the significance of PARP inhibition as a way to sensitize CRC to DNA damaging agents currently used in treatment of CRC. Recently, a novel approach to colon cancer therapy in which 5-fluorodeoxyuridine (FdUrd) is combined with a small molecule PARP inhibitor has been suggested [11]. Such PARP inhibitors sensitized both mismatch repair proficient and deficient colon cancer cell lines to FdUrd because BER turned out to be a critical repair pathway when these cells were exposed to FdUrd. These findings raise a possibility that therapies that combine FdUrd with a PARP inhibitor may act against colon cancer cells despite the fact that they do not have defects in homologous recombination [11]. Thus, in view of incoming possibility of PARP inhibitor therapy in colorectal cancers (CRCs) it is important to reveal the range of expression of PARP protein in clinical samples of this cancer. However, little is known about PARP-1 protein expression in CRC [8, 12], specifically the extent of PARP protein expression in clinical specimens of CRC is not known. On the other hand, it has been pointed out that a low expression or lack of the target protein could influence the interpretation of clinical trials of PARP inhibitors [13].

The purpose of this report is to assess the expression of PARP-1 protein in CRC and to explore its association with several clinicopathological factors such as age and sex of the patient, Astler-Coller stage of the disease, grade and site of the tumor.

Material and methods

Patients

The study was based on tumor tissue from 151 unselected, consecutive patients who met the following criteria: 1) had undergone a potentially curative colorectal resection for sporadic CRC (absence of relevant family history at the time of admission to the hospital); 2) had no chemotherapy or radiotherapy prior to the operation; 3) invasive adenocarcinoma Astler-Coller B2 or C without involvement of resection margins was diagnosed by histopathological examination; 4) distant metastases at the time of operation were excluded.

Tumor pathology and tissue microarray construction

Tumor tissue was fixed in buffered 10% formalin and embedded in paraffin. Sections ($4 \mu m$ thick) were stained with hematoxylin and eosin for histopathological diagnosis. A pathology review was conducted at the Department of Pathology, Pomeranian Medical University in Szczecin by two pathologists (PD, WD) associated with the study to confirm histological diagnosis of the colorectal cancer type. Representative histological slides were used for tissue microarray construction. Two different regions of tumors in the area of outer invasive margin of cancer with highest mitotic activity were identified and marked on hematoxylin and eosin stained sections. The corresponding areas on the tissue paraffin blocks were cored and transferred to a recipient master block using a Tissue Microarrayer (Beeacher Instruments, Silver Spring, MD, USA). Each core was 0.6 mm wide. The recipient block was cut and sections were transferred to coated slides. One slide was stained with hematoxylin and eosin and a subsequent slide for immunohistochemistry.

Immunohistochemistry

Slides with TMs were deparaffinized, rehydrated, and endogenous peroxidase activity was blocked. Slides were immersed in pH 6.0 buffer and heat induced antigen retrieval was performed in a water bath at 98°C for 20 min. Monoclonal anti-PARP-1 antibody (F-2, dilution 1:500; Santa Cruz Biotechnology, Santa Cruz, CA) was used. Slides were incubated for 30 min and immunostained using the Dako EnVision[™]+ kit according to the manufacturer's instructions. The reaction was developed with a diaminobenzidine substrate – chromogen solution and slides were counterstained with hematoxylin. Positive staining in stromal lymphocytes served as a built-in positive control. Appropriate positive and negative controls were run. Thus, the immunohistochemical procedure for all TMs from 151 tumors was performed at the same time under identical conditions and with the use of the sensitive EnvisionTM+ visualization system. Detection methods using signal amplification with HRP-labeled polymer (such as Envision[™]+) have been shown to be more sensitive than methods without such a layer of amplification [14]. CRCs were labeled as proximal or distal in relation to the splenic flexure.

Scoring

Tumor cores were assessed by 3 observers (JH, AM, WD) who were blinded to clinical and pathological data. In cases of disagreement, the result was reached by consensus. To assess the immunohistochemical expression of PARP-1 we used the multiplicative quickscore method (QS) because it seems to be the most reliable and proved to be useful and reproducible [15]. Both intensity (0-3) and pattern (1-6) scores were assessed. Each intensity score was multiplied by its corresponding pattern score (1 = 0-4% of positive tumor cells; 2 = 5-19%; 3 = 20-39%; 4 = 40-59%; 5 = 60-79%; 6 = 80-100%) to obtain the final QS. Nuclear PARP-1 expression was graded as low (QS: 0-9) or high (QS: 10-18). In order to reach the QS, all tumor cells in the core of the tissue microarray were counted.

Statistics

Since the distribution of QS values was significantly different from normal distribution (Shapiro-Wilk test), non-parametric tests were used for the analysis. Association of QS values with categorical variables was analyzed with Mann-Whitney test. The association between the presence of high PARP nuclear immunoreactivity (QS > 9) and other categorical variables was analyzed with Fisher exact test. A multivariate logistic regression model was used to find the independent factors associated with high QS values. P < 0.05 was considered statistically significant. STATISTICA version 10 (StatSoft Inc., Tulsa, OK., USA) was used for the statistical analysis.

Results

The mean age of patients was 60.8 ± 10.0 years, with a range of 34-83 years, and a median of 62 years. Table I lists other clinicopathological characteristics of 151 tumors and patients.

There was a wide variation in PARP-1 protein expression in the CRCs. Immunohistochemical staining with the PARP antibody revealed strong nuclear reaction in tumor cells (Fig. 1A, C) in the majority of CRCs. The remaining tumors exhibited a moderate or low level of PARP-1 expression, or were PARP-1 negative (Fig. 1B, D). Figure 1 shows representative examples of PARP-1 positive and PARP-1 negative CRCs. The percentage of PARP-1 positive tumor cells differed among CRCs. In some CRCs there was also a variation in intensity of PARP-1 protein expression among tumor cells. The distribution of nuclear PARP quickscores (QS) among 151 CRCs is shown in Fig. 2. PARP-1 immunoexpression, although of lower intensity, could also be found in the nuclei of some lymphocytes and stromal cells (Fig. 1A, C).

High PARP nuclear immunoreactivity (QS > 9) was found in 68.2% (103/151) of all cases. In turn, 31.8% (48/151) of tumors showed low PARP immunoreactivity (QS \leq 9) including 9 (6%) CRCs with no immunoreactivity.

There was a statistically significant association between nuclear PARP-1 QS and the site of the CRC. A high PARP expression was detected in a larger percentage of colon cancers (68/86; 79.1%) than rectal tumors (35/65; 53.9%) (p = 0.001), i.e. it was 1.5 times more frequent in colon than in rectal cancer. The mean PARP-1 score was 1.27 times higher in colon vs. rectal cancers (p = 0.009) (Table I). There was also a statistically significant association between nuclear PARP-1 QS and Astler-Coller stage (mean PARP-1 QS in B2 vs. C = 13.0 ± 5.4 vs. 10.6 ± 6.3, p = 0.018). No other statistically significant associations between PARP-1 expression and clinicopathologic characteristics were found.

When QS > 9 vs. \leq 9 was used as the cut-off level, univariate logistic regression analysis has shown that the odds ratio (OR) of QS > 9 was 3.24 (95% CI: 1.58-6.64, p = 0.001) for colon as compared with rectal tumors. A multivariate logistic regression analysis adjusted for

Table I. Mean PARP QS^{*} in relation to clinicopathological characteristics

N (%)	Mean \pm SD	Р
80 (53)	11.40 ± 6.00	0.434
71 (47)	12.04 ± 6.11	
83 (56)	11.42 ± 5.97	0.411
65 (44)	12.05 ± 6.04	
68 (45)	13.02 ± 5.43	0.018
83 (55)	10.61 ± 6.34	
86 (57)	12.90 ± 5.49	0.009
65 (43)	10.12 ± 6.42	
119 (79)	11.52 ±5.96	0.3478
32 (21)	12.34 ± 6.40	
	80 (53) 71 (47) 83 (56) 65 (44) 68 (45) 83 (55) 86 (57) 65 (43) 119 (79)	$80 (53)$ 11.40 ± 6.00 $71 (47)$ 12.04 ± 6.11 $83 (56)$ 11.42 ± 5.97 $65 (44)$ 12.05 ± 6.04 $68 (45)$ 13.02 ± 5.43 $83 (55)$ 10.61 ± 6.34 $86 (57)$ 12.90 ± 5.49 $65 (43)$ 10.12 ± 6.42 $119 (79)$ 11.52 ± 5.96

*quickscore, **with regard to splenic flexure

age, sex, grade and Astler-Coller stage demonstrated that the CRC site was the only independent parameter significantly associated with PARP-1 expression (OR = = 3.72, 95% CI: 1.75-7.90, p = 0.0006).

Discussion

The introduction of PARP inhibitors has become an exciting novel approach to treatment of human cancers. However, despite significant progress in understanding the role of PARP-1 in DNA repair and other biological processes, the level and extent of PARP-1 protein expression in major tumor types, including CRC has remained largely unknown and is currently intensively investigated e.g. in breast cancer [7], ovarian cancer [16], hepatocellular cancer [17], pancreatic cancer [18], melanoma [19], and glioblastoma [20]. Specifically it is not clear whether PARP-1 overexpression is a characteristic feature of particular tumors, their subtypes or subpopulations of tumor cells within a given tumor. This knowledge seems to be necessary to properly assess the results of clinical trials involving targeted therapy with PARP-1 inhibitors [13]. However, little is known about the range of PARP-1 protein expression in clinical specimens of CRC. Positive immunohistochemical expression of PARP-1 was found in 97.7% (42/43) of CRCs [21], 82.1% (23/28) of CRCs [12], and 58.3% (35/60) of colorectal adenomas and pT1 CRCs (however, the exact percentage of CRCs that expressed PARP-1 protein was not given in this report) [8]. An association between PARP-1 protein expression and clinicopathological char-

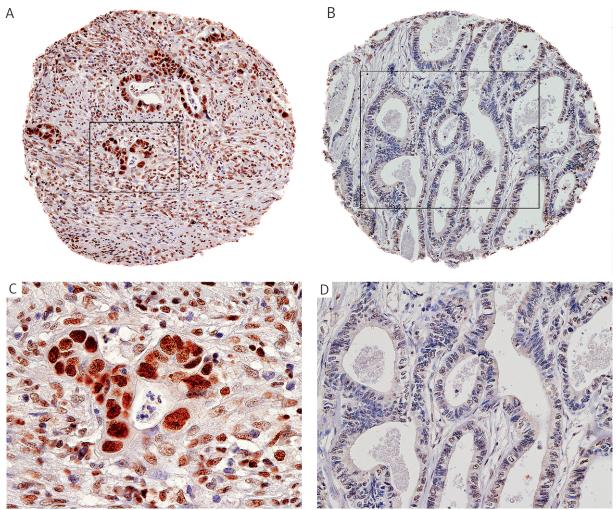

Fig. 1. PARP-1 expression in colorectal cancers (immunohistochemical reaction with PARP-1 monoclonal antibody). A and B. Two cores from a tissue microarray, one (A) with PARP-1 protein expression in nuclei of tumor cells, the other (B) negative for PARP-1 protein (original magnification $100 \times$). C and D. High magnification $(400 \times)$ of boxed area from A (strong nuclear PARP-1 expression) and B (PARP-1 negative tumor cells)

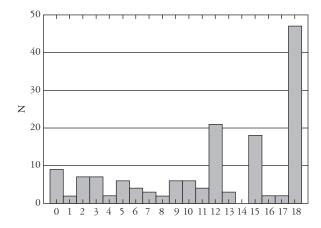

Fig. 2. Distribution of quickscores (QS) of nuclear PARP-1 expression in 151 colorectal carcinomas

acteristics such as age and sex of the patient, Astler-Coller stage of the disease, grade and site of the tumor has not been studied to date. In this report we evaluated PARP-1 expression in 151 CRCs in order to provide detailed information on PARP-1 protein expression in this cancer and at the same time to broaden our still incomplete knowledge about PARP expression in clinical specimens of human primary cancers. We found that:

- the majority of CRCs exhibited a high expression of nuclear PARP-1 protein;
- CRCs constitute a heterogeneous group of tumors with respect to PARP-1 expression, with some tumors expressing high and other cancers – lower levels of this protein;
- approximately 6% of CRCs did not exhibit PARP-1 protein expression, and altogether, 32% of all tumors exhibited low PARP-1 protein expression. Low or no PARP-1 protein expression may have important therapeutic implications because such tumors may be refractory to treatment with PARP inhibitors (due to lack of the target protein) and therefore they may require different therapeutic approaches. Clinical be-

havior including response to treatment of PARP-1 protein negative CRCs is currently unknown and requires further studies. In this context it is of interest that $PARP-1^{-/-}$ cells display enhanced genomic instability including chromosome aberrations, both in the absence of and after DNA damage [22, 23];

• nuclear PARP-1 protein expression was significantly associated with the tumor site (colon vs. rectum) and Astler-Coller stage (B2 vs. C).

We also noticed that expression of PARP-1 was significantly increased in cancer cells as compared with normal stromal cells. A similar phenomenon has been reported in a small group of patients with CRCs [21]. A slightly elevated level of PARP-1 mRNA was also found in a group of 26 colon cancers as compared to normal colon mucosa [24].

Loss of PARP-1 activity following treatment with PARP inhibitors may induce synthetic lethality of tumor cells whose homologous recombination-dependent DNA double strand breaks repair is impaired because of mutations in BRCA1 or BRCA2 [2]. For example, deficiency in DNA repair through homologous recombination, which is a characteristic feature of BRCA1/2-associated tumors, has been exploited in treatment of breast cancers with PARP-inhibitors. However, it seems that germline mutations are not necessary to obtain the therapeutic effect because BRCA1non-related tumors may also constitute a potential target for some PARP inhibitors [25]. Recently it has been suggested that CRCs displaying microsatellite instability and deficient in double strand break repair due to mutation in MRE11 gene (which is involved in DNA repair through homologous recombination) can show a higher sensitivity to PARP-1 inhibition, i.e. they also can exhibit a synthetic lethality phenomenon [26]. Therefore, PARP positive CRCs might also be sensitive to such treatment. Another recent report suggests that small molecule PARP inhibitors sensitize colon cancer cell lines to FdUrd irrespective of their mismatch repair status [11]. This raises a possibility that therapies that combine FdUrd with a PARP inhibitor may act against colon cancer cells despite the fact that they do not have defects in homologous recombination [11]. In view of those results the information on PARP protein expression in CRCs seems to be of utmost importance for designing clinical trials with the use of PARP inhibitors and proper interpretation of results.

In conclusion, we showed here for the first time that the level of PARP-1 protein nuclear expression is associated with the site of CRC and is heterogeneous across clinical specimens of CRC. We also showed that the majority of CRCs expressed a high level of nuclear PARP-1 protein but minority of tumors exhibited a low level of PARP-1 protein expression. The findings seem to indicate that a subset of patients with low or no PARP-1 protein expression may not respond to PARP inhibitor therapy or may benefit very little. Therefore, we suggest that future clinical trials involving PARP-1 inhibitors in CRC should take into account PARP protein expression in tumor cells. Clearly, further research is needed on the association of PARP-1 protein expression with clinical outcome of patients with CRCs treated with PARP inhibitors.

This study was supported by Pomeranian Medical University Research Program grant no. WL-125-01/S/11.

References

- Schreiber V, Dantzer F, Ame JC, et al. Poly(ADP-ribose): novel functions for an old molecule. Nat Rev Mol Cell Biol 2006; 7: 517-528.
- Farmer H, McCabe N, Lord CJ, et al. Targeting the DNA repair defect in BRCA mutant cells as a therapeutic strategy. Nature 2005; 434: 917-921.
- Bryant HE, Schultz N, Thomas HD, et al. Specific killing of BRCA2-deficient tumours with inhibitors of poly(ADP-ribose) polymerase. Nature 2005; 434: 913-917.
- Comen EA, Robson M. Inhibition of poly(ADP)-ribose polymerase as a therapeutic strategy for breast cancer. Oncology (Williston Park) 2010; 24: 55-62.
- 5. Basu B, Yap TA, Molife LR, et al. Targeting the DNA damage response in oncology: past, present and future perspectives. Curr Opin Oncol 2012; 24: 316-324.
- Domagala P, Huzarski T, Lubinski J, et al. Immunophenotypic predictive profiling of BRCA1-associated breast cancer. Virchows Arch 2011; 458: 55-64.
- 7. Domagala P, Huzarski T, Lubinski J, et al. PARP-1 expression in breast cancer including BRCA1-associated, triple negative and basal-like tumors: possible implications for PARP-1 inhibitor therapy. Breast Cancer Res Treat 2011; 127: 861-869.
- Nosho K, Yamamoto H, Mikami M, et al. Overexpression of poly(ADP-ribose) polymerase-1 (PARP-1) in the early stage of colorectal carcinogenesis. Eur J Cancer 2006; 42: 2374-2381.
- Stern MC, Conti DV, Siegmund KD, et al. DNA repair singlenucleotide polymorphisms in colorectal cancer and their role as modifiers of the effect of cigarette smoking and alcohol in the Singapore Chinese Health Study. Cancer Epidemiol Biomarkers Prev 2007; 16: 2363-2372.
- Solier S, Zhang YW, Ballestrero A, et al. DNA damage response pathways and cell cycle checkpoints in colorectal cancer: current concepts and future perspectives for targeted treatment. Curr Cancer Drug Targets 2012; 12: 356-371.
- Geng L, Huehls AM, Wagner JM, et al. Checkpoint signaling, base excision repair, and PARP promote survival of colon cancer cells treated with 5-fluorodeoxyuridine but not 5-fluorouracil. PLoS One 2011; 6: e28862.
- Idogawa M, Yamada T, Honda K, et al. Poly(ADP-ribose) polymerase-1 is a component of the oncogenic T-cell factor-4/betacatenin complex. Gastroenterology 2005; 128: 1919-1936.
- 13. Domagala P, Lubinski J, Domagala W. Iniparib in metastatic triple-negative breast cancer. N Engl J Med 2011; 364: 1780.
- Chung GG, Kielhorn EP, Rimm DL. Subjective differences in outcome are seen as a function of the immunohistochemical method used on a colorectal cancer tissue microarray. Clin Colorectal Cancer 2002; 1: 237-242.
- Detre S, Saclani Jotti G, Dowsett M. A "quickscore" method for immunohistochemical semiquantitation: validation for oestrogen receptor in breast carcinomas. J Clin Pathol 1995; 48: 876-878.
- Barnett JC, Bean SM, Nakayama JM, et al. High poly(adenosine diphosphate-ribose) polymerase expression and poor survival in advanced-stage serous ovarian cancer. Obstet Gynecol 2010; 115: 49-54.

- Shimizu S, Nomura F, Tomonaga T, et al. Expression of poly-(ADP-ribose) polymerase in human hepatocellular carcinoma and analysis of biopsy specimens obtained under sonographic guidance. Oncol Rep 2004; 12: 821-825.
- Klauschen F, von Winterfeld M, Stenzinger A, et al. High nuclear poly-(ADP-ribose)-polymerase expression is prognostic of improved survival in pancreatic cancer. Histopathology 2012 [Epub].
- Csete B, Lengyel Z, Kadar Z, et al. Poly(adenosine diphosphateribose) polymerase-1 expression in cutaneous malignant melanomas as a new molecular marker of aggressive tumor. Pathol Oncol Res 2009; 15: 47-53.
- Galia A, Calogero AE, Condorelli R, et al. PARP-1 protein expression in glioblastoma multiforme. Eur J Histochem 2012; 56: e9.
- 21. Lin L, Li J, Wang Y, et al. Relationship of PARG with PARP, VEGF and b-FGF in colorectal carcinoma. Chin J Cancer Res 2009; 21: 135-141.
- Wang ZQ, Stingl L, Morrison C, et al. PARP is important for genomic stability but dispensable in apoptosis. Genes Dev 1997; 11: 2347-2358.
- de Murcia JM, Niedergang C, Trucco C, et al. Requirement of poly(ADP-ribose) polymerase in recovery from DNA damage in mice and in cells. Proc Natl Acad Sci U S A 1997; 94: 7303-7307.
- Ossovskaya V, Koo IC, Kaldjian EP, et al. Upregulation of Poly (ADP-Ribose) Polymerase-1 (PARP1) in triple-negative breast cancer and other primary human tumor types. Genes Cancer 2010; 1: 812-821.
- 25. Inbar-Rozensal D, Castiel A, Visochek L, et al. A selective eradication of human nonhereditary breast cancer cells by phenanthridine-derived polyADP-ribose polymerase inhibitors. Breast Cancer Res 2009; 11: R78.
- Vilar E, Bartnik CM, Stenzel SL, et al. MRE11 deficiency increases sensitivity to poly(ADP-ribose) polymerase inhibition in microsatellite unstable colorectal cancers. Cancer Res 2011; 71: 2632-2642.

Address for correspondence

Prof. Wenancjusz Domagala MD Department of Pathology Pomeranian Medical University ul. Unii Lubelskiej 1 71-252 Szczecin tel./fax +48 91 487 00 32 e-mail: wenek@pum.edu.pl